Dr. Arthur Zakaryan, DDS – Clinical Case (Moscow, Russia)

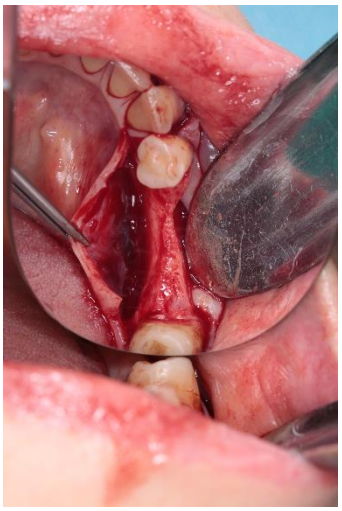

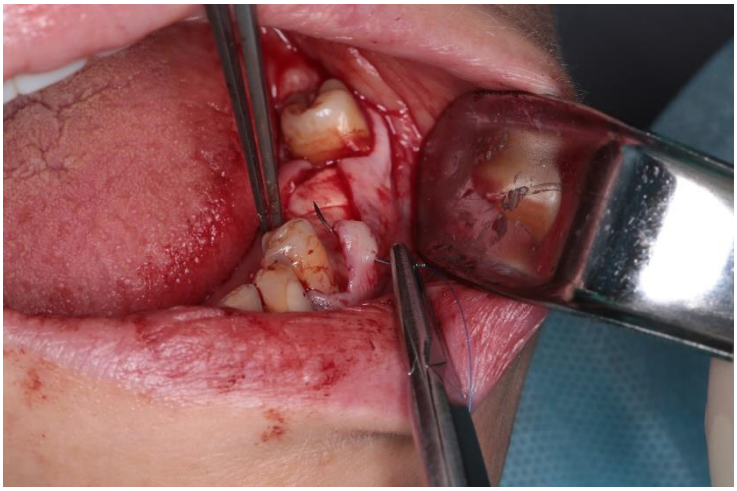
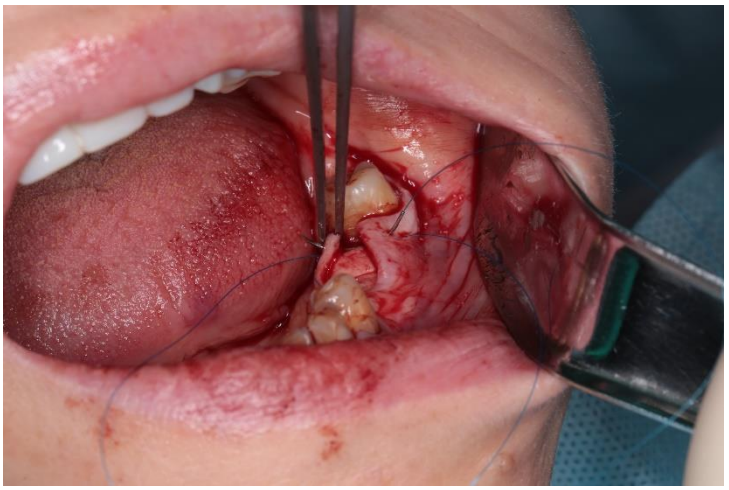
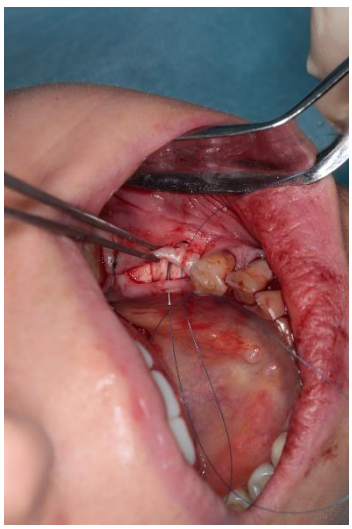

Dr. Arthur Zakaryan, DDS – Clinical Case (Moscow, Russia)

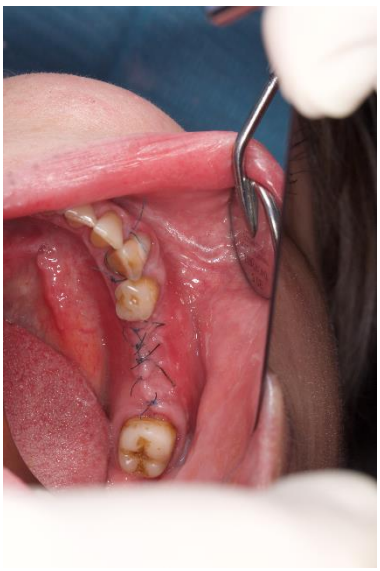

5 months later

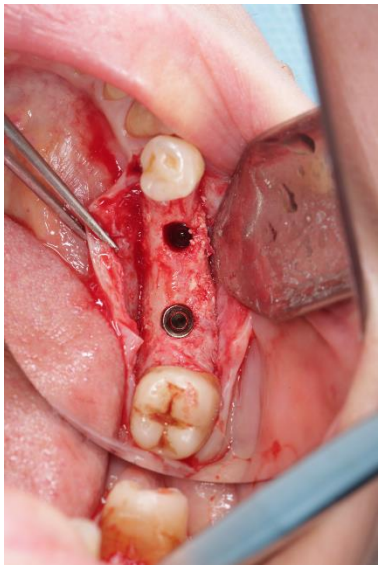

Before

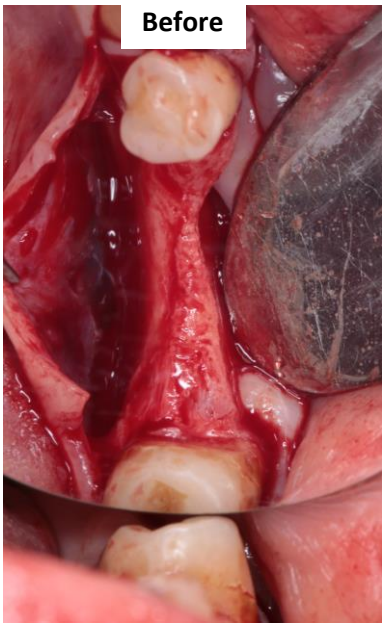
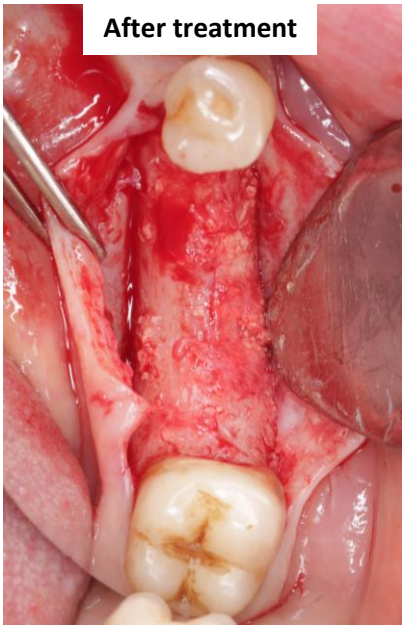
After treatment